

Gennady Mukolayovich Rudenko, Kateryna Vadimovna Khromykh,  
Marina Olexandrovna Shalamai, Irina Valerianovna Storozhuk,  
Irina Ivanovna Andrikevich, Igor Mukolayovich Vovchuk

Received: 12.01.2018  
Accepted: 12.07.2018  
Published: 31.10.2018

## Zmiany morfologiczne błony śluzowej u dzieci z przewlekłą chorobą żołądka i dwunastnicy oraz zakażeniem cytotoksycznymi szczepami bakterii *Helicobacter pylori*

Morphological changes of the mucous membrane in children with chronic gastroduodenal pathology and infection with cytotoxic strains of *Helicobacter pylori*

Department of Paediatrics, Vinnytsia Pyrohov Memorial National Medical University, Vinnytsia, Ukraine  
Correspondence: Kateryna Khromykh, 15 Saksaganskogo str., apt. 58, Vinnytsia, Ukraine, 21032, tel.: +380634009099, e-mail: kate\_khromykh@yahoo.com

### Streszczenie

**Wstęp:** *Helicobacter pylori* odgrywa główną rolę w rozwoju przewlekłej choroby żołądka i dwunastnicy. Zakażenie tą bakterią dotyczy 25% populacji w krajach rozwiniętych i około 90% w krajach rozwijających się. Najbardziej wirulentne szczepy CagA-pozytywne (+) powodują intensywną odpowiedź komórkową w postaci stanu zapalnego błony śluzowej żołądka, proliferacji komórek i apoptozy. **Materiał i metody:** Badaniem objęto 75 dzieci w wieku 10–18 lat z przewlekłą chorobą żołądka i dwunastnicy związaną z zakażeniem *Helicobacter pylori*. Ocenę morfologiczną i morfometryczną błony śluzowej żołądka przeprowadzono w zależności od obecności cytotoksycznych szczepów *Helicobacter pylori*. **Wyniki:** W grupie dzieci zakażonych szczepami CagA (+) postać aktywna i głęboka zapalenia żołądka i dwunastnicy [odpowiednio 21 (28,00%) i 20 (26,67%)] występowała częściej niż w grupie dzieci zakażonych szczepami CagA (–) [odpowiednio 10 (13,33%) i 13 (17,33%)]. **Omówienie:** Badania morfologiczne umożliwiają ocenę ilościową i jakościową zmian w błonie śluzowej żołądka u pacjentów z chorobą żołądka i dwunastnicy związaną z zakażeniem *Helicobacter pylori*. Zwiększają tym samym jakość diagnostyki i pozwalają przewidzieć przebieg choroby. **Wnioski:** Badanie morfologiczne wykazało, że zakażenie cytotoksycznymi szczepami bakterii *Helicobacter pylori* przyczynia się do powstawania istotnych zmian w błonie śluzowej żołądka u dzieci z chorobą żołądka i dwunastnicy.

**Słowa kluczowe:** dzieci, *Helicobacter pylori*, przewlekłe zapalenie żołądka, zapalenie żołądka i dwunastnicy, błona śluzowa żołądka

### Abstract

**Introduction:** *Helicobacter pylori* plays the main role in the development of chronic pathology of the gastroduodenal area. *Helicobacter pylori* infects 25% of the population in developed countries and up to 90% in developing countries. The most virulent are CagA positive (+) strains of *Helicobacter pylori*, which cause an intense cellular response, i.e. inflammation of the stomach mucous membrane, cell proliferation and cell death. **Material and methods:** We examined 75 children, aged 10 to 18 years, with chronic gastroduodenal pathology associated with *Helicobacter pylori*. A morphological and morphometric study of the stomach mucous membrane was performed depending on the presence of cytotoxic strains of *Helicobacter pylori*. **Results:** In children infected with CagA (+) strains of *Helicobacter pylori*, active and deep chronic gastritis and gastroduodenitis [21 (28.00%), 20 (26.67%), respectively] were more common than in children with CagA (–) strains [10 (13.33%), 13 (17.33%), respectively]. **Discussion:** Morphological studies provide an opportunity to determine quantitative and qualitative changes in the mucous membrane of the stomach in gastroduodenal pathology associated with *Helicobacter* infection. This increases the quality of diagnosis and predicts the course of the disease. **Conclusion:** A morphological study has shown that the presence of cytotoxic strains of *Helicobacter pylori* contributes to more significant changes in the gastric mucosa in children with chronic gastroduodenal pathology.

**Keywords:** children, *Helicobacter pylori*, chronic gastritis, gastroduodenitis, mucous membrane of the stomach

## INTRODUCTION

Pathologies of the digestive system, namely chronic gastritis and gastroduodenitis, occupy one of the leading places among diseases in children. Their prevalence is 58–78%. *Helicobacter pylori* plays the main role in the development of chronic gastroduodenal pathology. According to studies of the World Gastroenterology Organisation, the prevalence of *Helicobacter pylori* infection is 4–25% in countries with high socioeconomic status, while in developing countries, it reaches up to 90% or more<sup>(1,2)</sup>.

*Helicobacter pylori* infection is an important pathogenetic link in the development of the gastroduodenal pathology. *Helicobacter pylori* causes duodenal ulcers in 90–95% of cases and stomach ulcers in 60–80% of cases<sup>(3)</sup>.

The main pathogenetic factors of *Helicobacter pylori* involve the colonisation of the gastric mucosal bacteria, adhesion to the gastric epithelium, intracellular penetration, cytotoxins, pathogenicity islets, specific reactions to stress, and the human immune response to infection.

Currently, it is known that genomes of *Helicobacter pylori* contain genes, including *vacA*, *iceA*, *cagA* and *abA*, associated with an increased pathogenicity of the microorganism. The most virulent Cag positive (+) strains of *Helicobacter pylori* are thought to cause an intense cellular response: inflammation of the gastric and duodenal mucosa, cell proliferation and cell death<sup>(4-6)</sup>.

Chronic gastritis and gastroduodenitis is a clinical and morphological diagnosis; therefore, the diagnostic “gold standard” should be a morphological examination of the mucous membrane of the stomach, which makes it possible to determine the depth and nature of the lesion<sup>(7)</sup>. Despite significant advances in the study of gastroduodenal pathology in children, there are a number of problems related to investigations of morphological changes in the gastric mucosa in various forms of gastritis and gastroduodenitis, and to cytotoxic strains of *Helicobacter pylori*.

## AIM OF THE STUDY

The aim of the work was to study morphological changes of the gastric mucosa in children with chronic gastroduodenal pathology, depending on the presence of *Helicobacter pylori* and its cytotoxic strains.

## MATERIAL AND METHODS

During the course of our work, we examined 75 children, aged 10 to 18 years, with chronic gastroduodenal pathology, treated at the Paediatric Department Number 2 of the Vinnytsia Regional Children’s Clinical Hospital. The study was conducted in compliance with the main provisions of the GCP (1996) of the Council of Europe Convention on Human Rights and Biomedicine (dated 04.04.1997) of the Helsinki Declaration of the World Medical Association

on the Ethical Principles of Human Medical Scientific Research (1964–2000).

The examined children were divided into two groups depending on the cytotoxicity of *Helicobacter pylori* strains. The first group included 38 children (50.6%) who were infected with CagA (+) strains, and the second group contained 37 patients (49.3%) infected with Cag (–) strains of *Helicobacter pylori*. The control group consisted of 10 children with chronic gastritis and gastroduodenitis without *Helicobacter pylori* infection.

A general investigation performed for all patients involved collection of complaints, anamnesis, an overall clinical picture and laboratory and instrumental studies. Endoscopic examination of the upper gastrointestinal tract was carried out by using the OLYMPUS GIF-XPE apparatus with an intragastric pH meter. The presence of *Helicobacter pylori* was determined by a rapid urease test (URE-HP test). The presence of the cytotoxic CagA (+) strain of *Helicobacter pylori* was determined with an ELISA enzyme assay kit. At endoscopic examination, patients underwent a biopsy of the gastric mucosa with a subsequent morphological examination. For a morphological study, the biopsy material was fixed in a neutral 10% formalin solution. The next step after fixation was dehydration in alcohol of an increasing concentration, the purpose of which was to prepare tissues for pouring into paraffin. Micrometal sections were stained with haematoxylin–eosin using the van Gieson method. The obtained histological preparations were studied by microscope (Uranum) in a 100× and 200× magnification. In the stomach biopsy, the following were evaluated: the relative volume of epithelial cells, the height of epithelial cells, the diameter of epithelial cells, the relative volume of the affected epithelial cells, the relative volume of capillaries, erythrocyte sedimentation rate of capillary blood, the relative volume of glandular structures, and cell density of the infiltrate. In addition, the following were determined: the total area of the biopsy, the total number of cellular elements in the inflammatory infiltrate, the number of plasma cells, the number of lymphocytes, and the presence of intestinal metaplasia in the coat – jaw epithelium.

## RESULTS

The morphological analysis in children with chronic gastritis and gastroduodenitis showed that the superficial and inactive inflammatory process in the gastric mucosa predominated [44 (58.67%), 42 (56.00%), respectively], whereas deep and active changes were diagnosed in 33 (44.00%) and 31 patients (41.33%), respectively. Flexural metaplasia of the cervical mucosal epithelium of the stomach was noted in 58 patients (77.33%), of which 34 (58.62%) were infected with CagA (+) strains of *Helicobacter pylori*.

There was a difference in the histological picture between infected and not infected children. Inflammatory changes, manifested by diffuse lymphoplasmic infiltrates

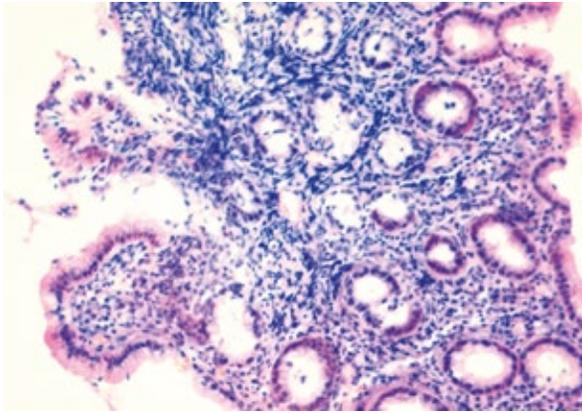

Fig. 1. Chronic non-atrophic deep inactive gastritis in a 13-year-old patient (K.). Haematoxylin–eosin staining. Magnification:  $\times 200$

with a predominance of lymphocytes in their own plate (Fig. 1), prevailed in children with chronic gastritis without *Helicobacter pylori* infection.

Children with chronic gastritis and gastroduodenitis associated with *Helicobacter pylori* infection presented with more pronounced changes in the gastric mucosa. Thin-cell metaplasia of the epithelium with focal fibrosis of its plate and lymphoplasmic inflammatory infiltrates, focal desquamation and dystrophy of the glandular epithelium, and the presence of lymphoid follicles indicates *Helicobacter pylori* – the associated nature of inflammation (Fig. 2).

In the morphological study of the gastric mucosa depending on the presence of cytotoxic strains, it was found that CagA (+) strains of *Helicobacter pylori* accompany changes that are more significant. In children infected with CagA (+) *Helicobacter pylori* strains, active and deep chronic gastritis and gastroduodenitis were more common [21 (28.00%), 20 (26.67%), respectively] than in those with CagA (–) *Helicobacter pylori* strains [10 (13.33%), 13 (17.33%), respectively].

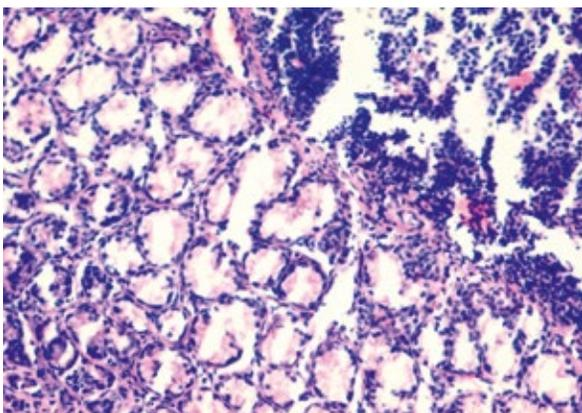

Fig. 2. Chronic non-atrophic moderate inactive gastritis with the presence of lymphoid follicles and focal thromboembolic metaplasia of the epithelium in a 13-year old patient (P.). Haematoxylin–eosin staining. Magnification:  $\times 200$

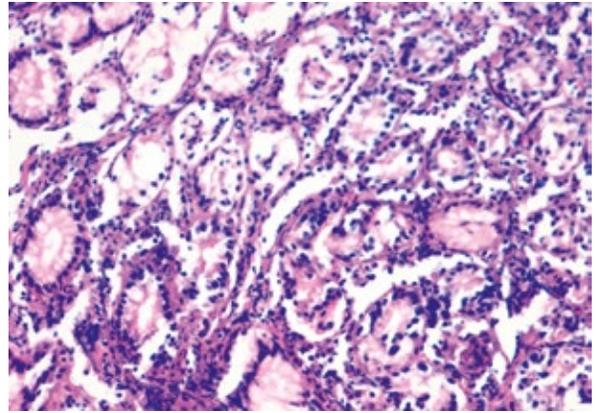

Fig. 3. Chronic non-atrophic deep gastritis with lesions of the glands, grade I activity with focal, small-cell metaplasia of the epithelium and the presence of lymphoid follicles in a 14-year-old patient (G.). Haematoxylin–eosin staining. Magnification:  $\times 200$

Intestinal metaplasia of the gastric mucosa was detected in 58 children (77.33%) with chronic gastritis and gastroduodenitis, of which 34 (58.62%) were infected with CagA (+) strains of *Helicobacter pylori*. Apart from small-cell lung and metastatic lymphoplasmosis, haemorrhages were observed in 5 children (6.67%) infected with CagA (+) *Helicobacter pylori* strains, which may be indicative of severe damage and increased rupture of the vascular walls. Also, a single biopsy of the gastric mucosa revealed the presence of diffuse lymphoplasmocytic infiltration of the own plate and lymphoid follicles combined with subcutaneous metaplasia of the periosteal and pharyngeal epithelium (Fig. 3).

In children with chronic gastritis and gastroduodenitis associated with CagA (–) strains of *Helicobacter pylori*, histological changes in the gastric mucosa were less pronounced: inactive inflammatory process in 27 patients (36.00%) and superficial changes in 23 patients (30.67%). Morphological changes in the mucous membrane of the stomach were manifested by moderate lymphoplasmocytic infiltration of the own plate with the presence of lymphoid follicles with

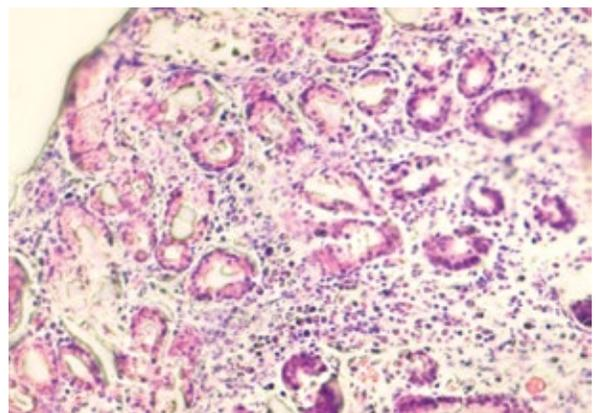

Fig. 4. Chronic non-atrophic deep inactive gastritis with focal, small-cell metaplasia of the epithelium and the presence of lymphoid follicles in a 12-year-old patient (S.). Haematoxylin–eosin staining. Magnification:  $\times 200$

small centres of lymphocyte proliferation and focal thromboembolic metaplasia (Fig. 4).

For a complete assessment of histological changes in the gastric mucosa in children with chronic gastritis and gastroduodenitis, a morphometric study of the biopsy was performed, which showed a difference depending on the presence of cytotoxic strains of *Helicobacter pylori*. In children with chronic gastritis and gastroduodenitis infected with CagA (+) strains, the total number of inflammatory cells (plasmocytes, lymphocytes) doubled ( $50.84 \pm 2.13$ ) compared to the equivalent indicator in children infected with CagA (-) strains of *Helicobacter pylori* ( $25.03 \pm 0.71$ ). The difference was statistically significant ( $p < 0.05$ ). The study found that in the gastric mucosa of children with chronic gastritis and gastroduodenitis associated with CagA (+) strains of *Helicobacter pylori*, there was a significant ( $p < 0.05$ ) increase in the number of plasmocytes ( $37.47 \pm 1.98$ ) and lymphocytes ( $10.61 \pm 0.47$ ) compared with patients infected with CagA (-) strains ( $18.81 \pm 0.50$  and  $5.35 \pm 1.99$ , respectively) (Tab. 1).

Also, the investigation revealed a significant ( $p < 0.05$ ) increase in the relative volume of affected epithelial cells in children infected with CagA (+) *Helicobacter pylori* strains ( $38.03 \pm 0.47\%$ ) compared with children with CagA (-) strains ( $30.73 \pm 0.37\%$ ). In addition, it was determined that the height of epithelial cells was significantly ( $p < 0.05$ ) lower (by 5%) in children infected with CagA (+) strains than in children infected with CagA (-) strains. Cellular density of infiltrates in patients infected with CagA (+) strains was significantly ( $p < 0.05$ ) higher (by 26%) compared with that of children infected with CagA (-) strains. Morphological and morphometric studies make it possible to determine quantitative and qualitative changes in the mucous membrane of the stomach in gastroduodenal pathology in children with *Helicobacter pylori* infection depending on the presence of cytotoxic strains, thereby increasing the quality and value of the diagnosis. Also, morphology enables one to predict the course of the disease and prevent complications, such as atrophy and dysplasia of the mucous membrane of the stomach.

## DISCUSSION

In contrast to the results of other studies that indicate the prevalence of the average degree of colonisation by *Helicobacter pylori* in children with chronic gastroduodenitis<sup>(8,9)</sup>, we have shown that most patients had a low degree of colonisation – 88 (50.29%); average colonisation was determined in 52 (29.71%) and high in 35 (20%) children. The analysis revealed that the occurrence of cytotoxic strains in children with chronic gastritis and gastroduodenitis depended on the degree of colonisation by *Helicobacter pylori*, with an average degree of probability ( $p < 0.05$ ). CagA (+) strains were more common in children with a high (51.92%) than with a low degree of colonisation (35.23%). Moreover, children with a high degree of colonisation were infected

Indices	Children with CagA (+) <i>Helicobacter pylori</i> strains, n = 38	Children with CagA (-) <i>Helicobacter pylori</i> strains, n = 37
Total count of inflammatory cells	$50.84 \pm 2.13^*$	$25.03 \pm 0.71$
Plasmocyte count	$37.47 \pm 1.98^*$	$18.81 \pm 0.50$
Lymphocyte count	$10.61 \pm 0.47^*$	$5.35 \pm 0.33$
Plasmocyte–lymphocyte ratio	$3.72 \pm 0.22$	$4.02 \pm 0.27$
Relative volume of epithelial cells [%]	$0.0978 \pm 0.0038$	$0.0962 \pm 0.0039$
Relative volume of capillaries [%]	$0.00270 \pm 0.00048$	$0.00267 \pm 0.00049$
Capillary–epithelium ratio	$0.0287 \pm 0.0038$	$0.0281 \pm 0.0034$
Height of epithelial cells [µm]	$15.42 \pm 0.25^*$	$16.23 \pm 0.24$
Relative volume of affected epithelial cells [%]	$38.03 \pm 0.47^*$	$30.73 \pm 0.37$
Cell density of infiltration	$15,861.37 \pm 119.77^*$	$11,681.30 \pm 123.24$

\*  $p < 0.05$  – the difference is significant compared to the indices of children with CagA (-) strains of *Helicobacter pylori*.

Tab. 1. Morphometric indices of the gastric mucosa in children with chronic gastroduodenal pathology associated with *Helicobacter pylori*

with CagA (+) strains of *Helicobacter pylori* in more cases (77.14%), compared to children who had an average degree of colonisation (51.92%) ( $p < 0.05$ ).

Morphological changes of the gastric mucosa in children with chronic gastritis and gastroduodenitis infected with CagA (+) *Helicobacter pylori* strains had a normal number of glands, slightly prolonged pits with focal thromboembolic epithelial metaplasia, plate fibrosis and expressed diffuse lymphoplasmic inflammatory infiltrates with the presence of segmental neutrophils and large lymphoid follicles in their own plate without replication centres. Also, in rare cases, dystrophic changes and focal desquamation of the glandular epithelium were observed. In 5 children (6.67%) with chronic gastritis and gastroduodenitis infected with *Helicobacter pylori* CagA (+) strains, haemorrhages were observed, the presence of which may indirectly indicate damage and increased brittleness of the vascular walls. In this case, the morphological changes in the mucosa of children with CagA (-) strains of *Helicobacter pylori* were mainly accompanied by moderate lymphoplasmic infiltration of the plate with the lymphoid follicles with small centres of lymphocyte reproduction and focal thromboembolic metaplasia of the epithelium. There are reports, for example studies by Meanu, which demonstrate a 12-fold increase in the risk of developing intestinal metaplasia in adults who are infected with CagA (+) strains<sup>(10,11)</sup>. In Zak (2010), intestinal metaplasia was detected in 86.7% of adult patients<sup>(12)</sup>, while the development of intestinal metaplasia in children with chronic gastritis and gastroduodenitis in the course of infection with CagA (+) strains remains unknown<sup>(13)</sup>.

Among all morphologically examined children with chronic gastritis and gastroduodenitis, 58 (77.33%) patients (77.33%) were diagnosed with small-cell metaplasia, which was more common in patients with CagA (+) strains of *Helicobacter pylori* (34 children, 58.62%).

## CONCLUSIONS

1. The morphological study has led to a conclusion that the presence of cytotoxic strains of *Helicobacter pylori* causes more significant changes in the gastric mucosa. In children with gastritis and gastroduodenitis infected with t CagA (+) strains of *Helicobacter pylori*, active and deep chronic changes prevailed [21 (28.00 ± 5.18%) and 20 patients (26.67 ± 5.11%), respectively], whereas in the majority of children with CagA (-) strains, the inflammatory process was inactive and superficial [27 (36.00 ± 5.54%) and 23 (30.67 ± 5.32%), respectively].
2. In a morphometric study, it was found that in children with chronic gastritis and gastroduodenitis infected with CagA (+) strains of *Helicobacter pylori*, the total number of inflammatory cells was doubled, compared with the group of children with CagA (-) strains. In addition, children with cytotoxic strains of *Helicobacter pylori* presented a significant increase ( $p < 0.05$ ) in the relative volume of epithelial cells and cell density of infiltrates (by 20% and 26%) and in the number of plasmocytes and lymphocytes (a double increase) compared with patients infected with CagA (-) strains.

### Conflict of interest

The authors do not report any financial or personal connections with other people or organisations that could adversely affect the content of the publication and claim the right to this publication.

### Acknowledgements

The authors thank professor Dudnyk Veronika for support.

## Piśmiennictwo

1. Kanivska LV, Kaushanskaya OV, Bedik NM et al.: [*Helicobacter pylori* as an actual problem of modern gastroenterology (review of literature)]. *Young Scientist* 2016; 2 (29): 156–160.
2. Stepanov YuM, Kovalenko OM, Oshmians'ka NYu: [*Helicobacter pylori* and morphofunctional characteristics of the gastric mucosa in patients with chronic reflux gastritis]. *Modern Gastroenterology* 2016; 6 (92): 24–29.
3. Lichkovskaya OL, Gnateyko OZ, Kech NR et al.: [Dynamics of the morphological state of the gastric mucosa in the early post-radiation period in children]. *Scientific Journal ScienceRise* 2016; 3/3 (20): 21–26.
4. Abaturov OYe, Zavgorodnya NYu: [Proliferative activity and antimicrobial resistance of the mucous membrane of the stomach in chronic HP-associated gastritis in children]. *Modern Pediatrics* 2012; 5 (45): 132–134.
5. Ryszczuk E, Roszko-Kirpsza I, Guzińska-Ustymowicz K et al.: EGFR and Bcl-2 in gastric mucosa of children infected with *Helicobacter pylori*. *Postepy Hig Med Dosw* (online) 2016; 70: 258–264.
6. Maciorkowska E, Kaczmarek M, Kemon A et al.: Comparative evaluation of gastric mucosa morphological changes in children and adults with positive IgG antibodies to *Helicobacter pylori*. *Rocz AM Białyst* 2003; 48: 100–104.
7. Aruin LI: [Morphological Diagnosis of Diseases of the Stomach and Intestines]. *Triada X, Moscow* 1998: 484.
8. Vartapetova EE, Salmova VS, Shcherbakov PL et al.: [Motor-evacuation disorders of the upper parts of the digestive tract with *Helicobacter pylori*-associated diseases in children]. *Paediatrics* 2008; 87: 19–26.
9. Zamani A, Bahremand S, Zarrineghal M et al.: [Results of endoscopic examination of the upper digestive tract in children with *H. pylori* infection and tenderness in the abdominal region]. *Paediatrics* 2008; 87: 26–31.
10. Makarenko EV: [Clinical significance of pathogenetic factors of *Helicobacter pylori*]. *RZHGGK* 2005; (3): 22–27.
11. Chuang CH, Yang HB, Sheu SM et al.: *Helicobacter pylori* with stronger intensity of CagA phosphorylation lead to an increased risk of gastric intestinal metaplasia and cancer. *BMC Microbiol* 2011; 11: 121.
12. Zak My: [Influence of toxigenic strains of *H. pylori* on morphological changes in the stomach mucus membrane in patients with chronic atrophic gastritis]. *Succana Gastroenterology* 2010; 5 (55): 37–42.
13. Maev IV, Govorun VM, Kucheryavyy YuA et al.: [Genetic polymorphism of interleukin-8 in patients with chronic gastritis and duodenal ulcer associated with *Helicobacter pylori*]. *Clinical Perspectives of Gastroenterology, Hepatology* 2008; (6): 3–8.